

Fig. 1

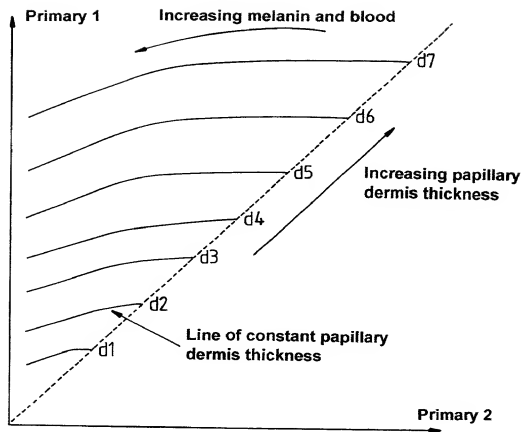

Fig. 2



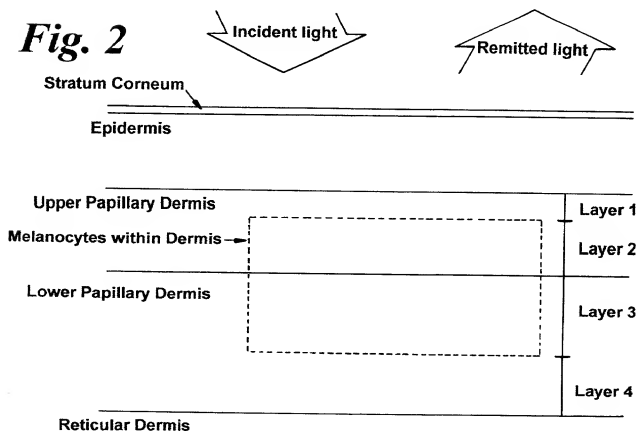

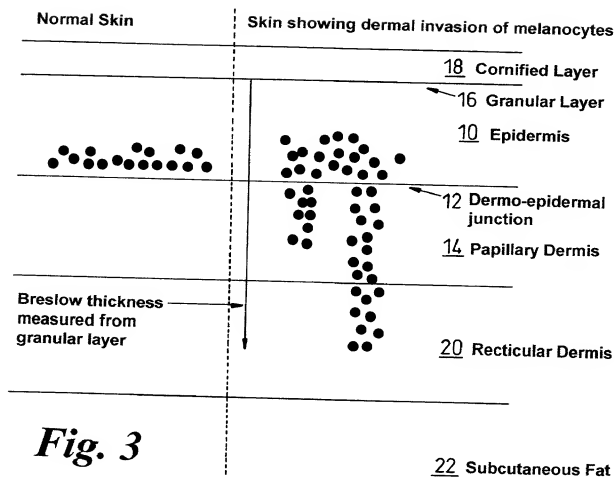

Fig. 3

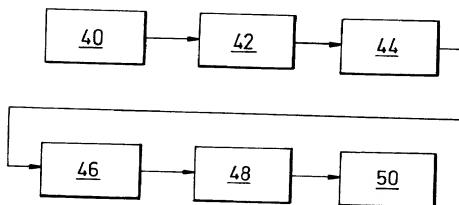

Fig. 4

Fig. 5

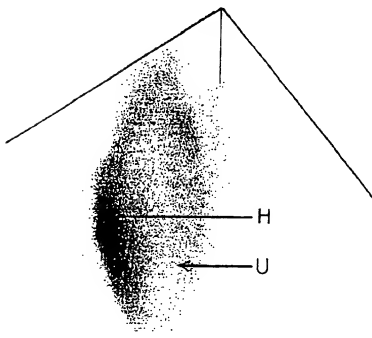

Fig. 6

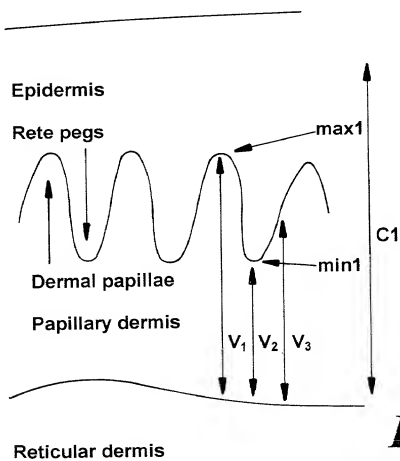

Fig. 8

Fig. 16

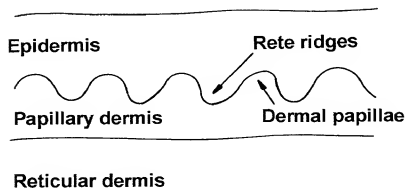

Fig. 9

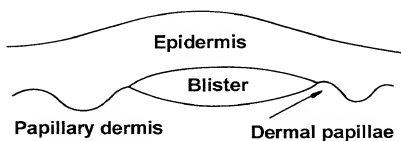

Fig. 10

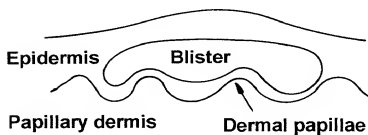

Fig. 11

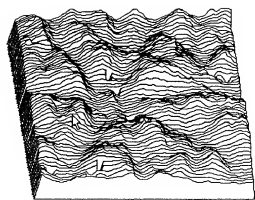

Fig. 12

Fig. 13

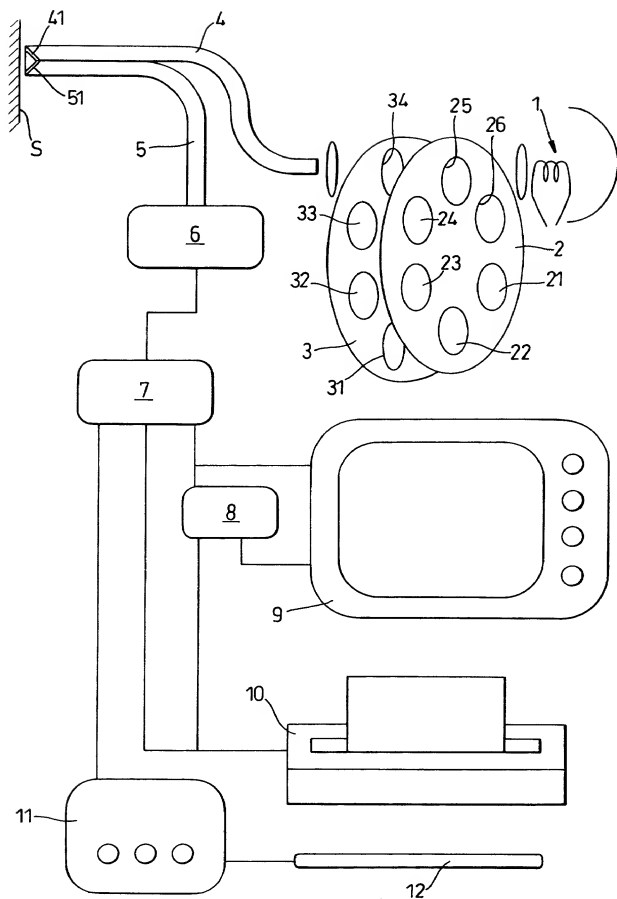

Fig. 14

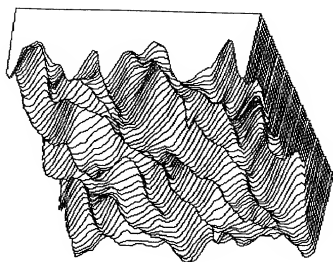

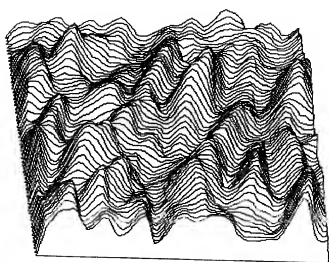

Fig. 15